

BRITAIN BORDER MALU PEDRA NEGRA  
BORDER COLLIE  
FEMEA  
NASC. 16/12/2021  
MICROCHIP. 900.233.003.461.174

V-D DIR



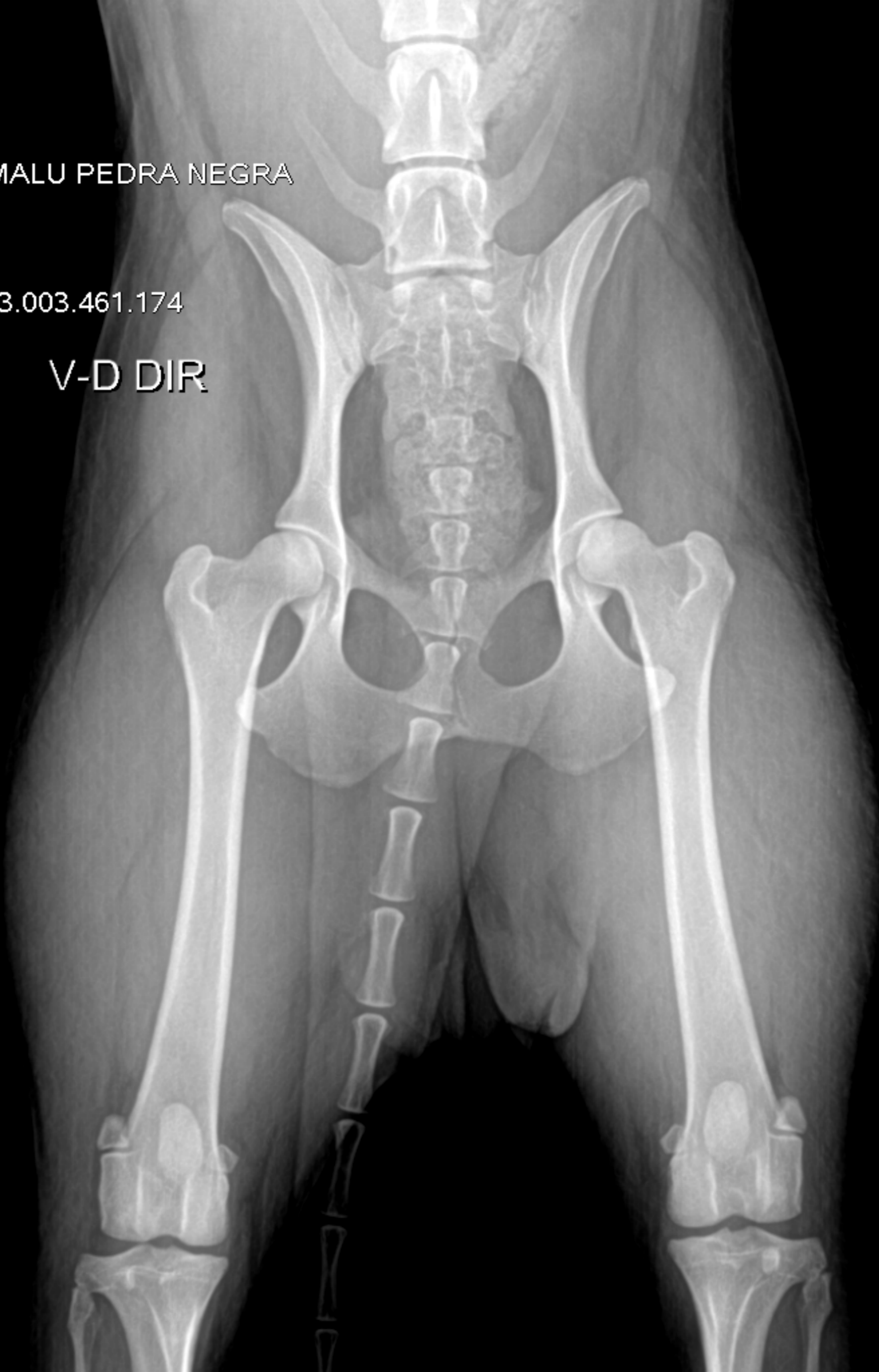

BRITAIN BORDER MALU PEDRA NEGRA  
BORDER COLLIE  
FEMEA  
NASC. 18/12/2021  
MICROCHIP. 900.233.003.461.174

Cr-Ca Dir



BRITAIN BORDER MALU PEDRA NEGRA  
BORDER COLLIE  
FEMEA  
NASC. 16/12/2021  
MICROCHIP. 900.233.003.461.174

Cr-Ca Esq

A lateral radiograph of a dog's forelimb. The image shows the humerus at the top, followed by the elbow joint where the radius and ulna meet. The radius is the larger bone on the side of the elbow, and the ulna is the smaller bone on the other side. The bones are well-defined against a dark background. The text 'Cr-Ca Esq' is overlaid on the right side of the image.

BRITAIN BORDER MALU PEDRA NEGRA  
BORDER COLLIE  
FEMEA  
NASC. 16/12/2021  
MICROCHIP. 900.233.003.461.174

M-L DIR



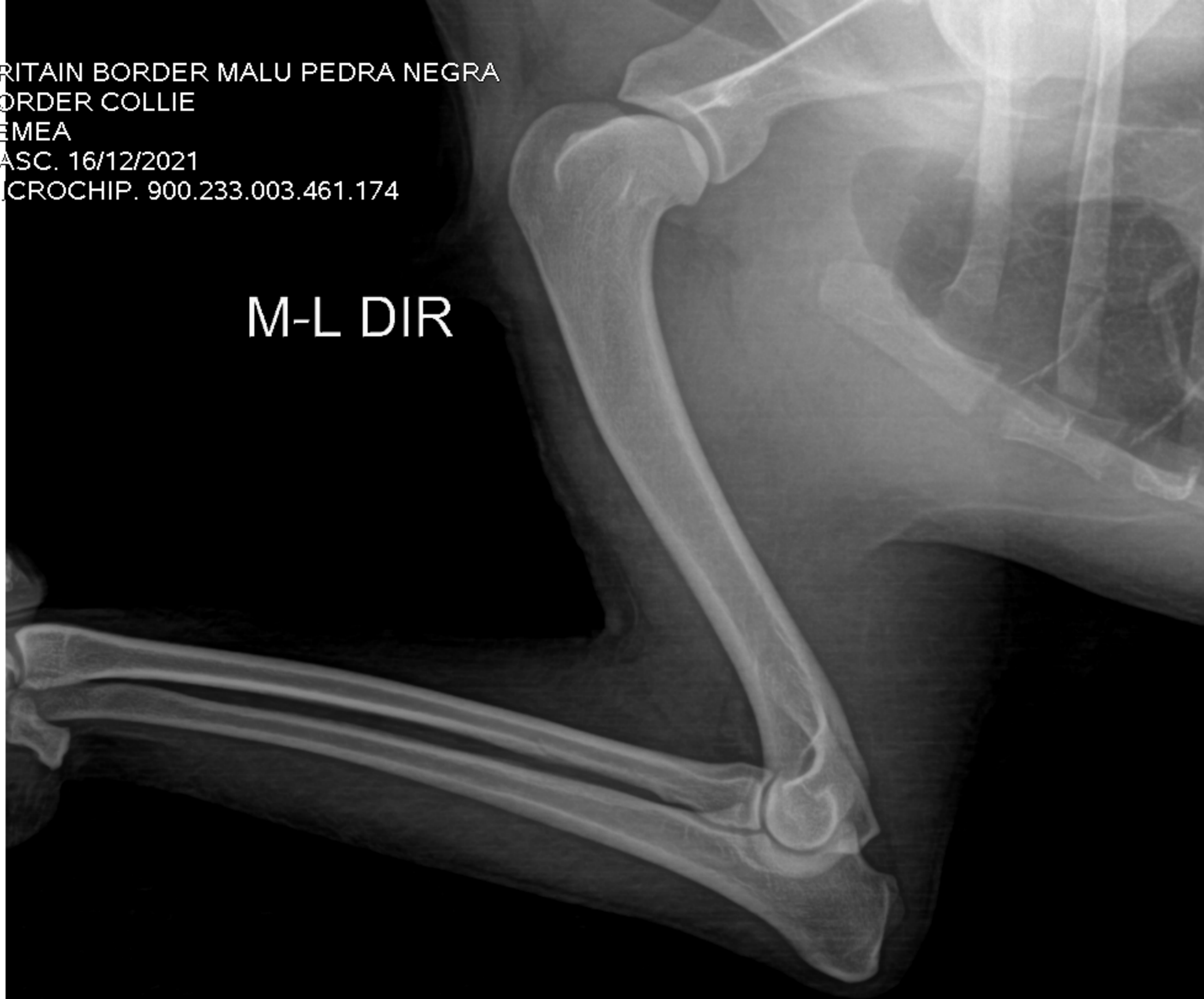

BRITAIN BORDER MALU PEDRA NEGRA  
BORDER COLLIE  
FEMEA  
NASC. 16/12/2021  
MICROCHIP. 900.233.003.461.174



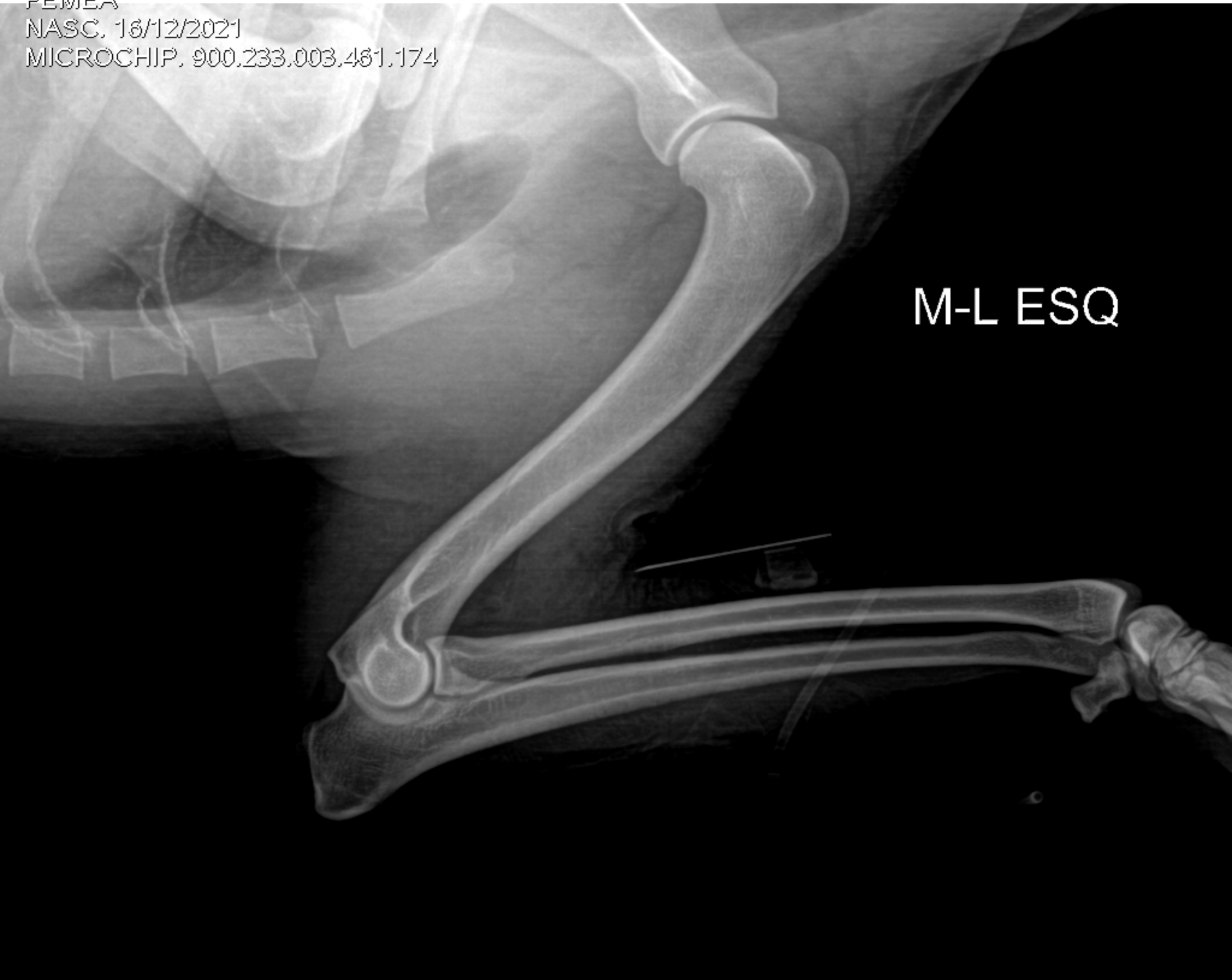

M-L ESQ